

DermaWound Case Studies



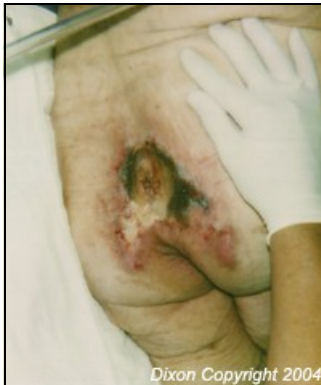

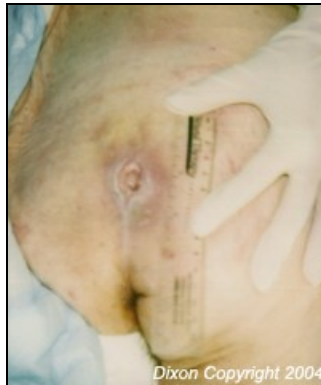

A.
Pressure & Bed Sores / Decubitus Ulcers
35 Y.O. Female with Cerebral Palsy, paraplegic since birth. Incontinent, bed sore of 9 month duration prior to using DermaWound Original Formula.
Completely healed after 45 days.
-Pics show before and after 35 Days & 11 Jars of DermaWound Original Formula.



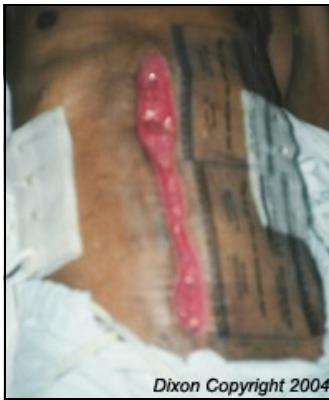

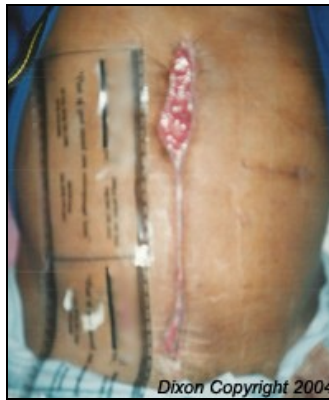

B.
Surgical Wound Dehiscence / Chronic Non-Healing Wound
56 Y.O. Male. Bowel resection 4.5 months prior for cancerous growth. Chronic Alcoholic. Status Post Surgical Abdominal Wound Dehiscence of 18 week duration with little improvement prior to using DermaWound Original Formula. Completely healed after 43 days.



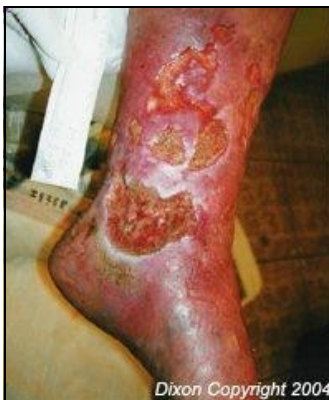

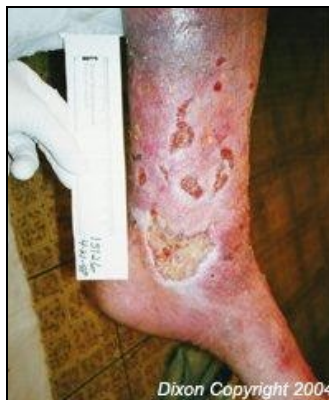

C.
Venous Stasis Ulcers
67 Y.O. Diabetic Male with Venous Stasis Ulcers, 19 year duration prior to using DermaWound Venous Stasis (VS) Formula.
Completely healed after 85 days.
-Pics show before and after 40 Days & 15 Jars of DermaWound Venous Stasis (VS) Formula.



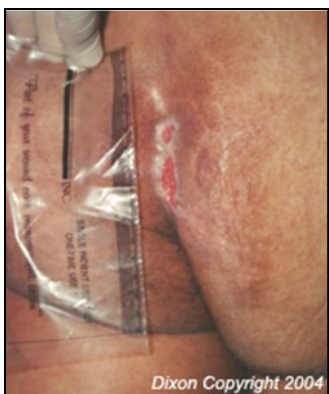

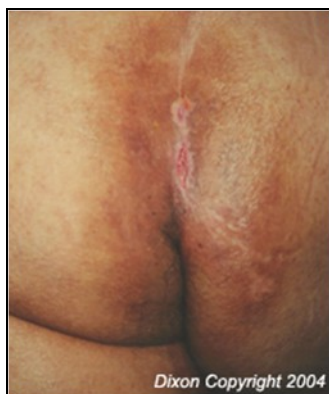

D.
Bed Sore / Pressure Sore / Sacral Decubiti
77 Y.O. Female. Insulin Dependent Diabetes Type II; Mild Cerebral Vascular Accident Incontinence of bowel and bladder; Arthritis. Stage II-III Pressure Sore had not improved in 6 months prior to application of DermaWound Hypo Formula.
Completely healed after 7 days.